Spontaneous regression of brain tumors in children: case report and literature review

Regresión espontánea de tumores cerebrales en niños: Reporte de caso y revisión de la literatura

José A. Franco-Jiménez¹, Abrahan A. Tafur-Grandett², Ricardo López-Orozco², Antonio Sosa-Nájera³

¹Pediatric Neurosurgery Department, Hospital Infantil de México Federico Gómez, National Institute of Health. Mexico City, Mexico.

²Neurosurgery Department, Centro Médico Lic. Adolfo López Mateos, Health Institute of the State of Mexico, Toluca. State of Mexico, México.

³ Department of Neurosurgery, Grupo Neurológico de Alta Especialidad, Hospital Ángeles Morelia. Morelia, Michoacan.

Financial Support and Sponsorship: Nil.

Conflict of Interest: There are no Conflict of Interest.

Resumen

Introducción: Se definen como lesiones ocupantes de espacio que presentan características radiológicas de tumores y que se resuelven espontáneamente durante el seguimiento radiológico. La regresión espontánea de tumores es un fenómeno raro, con una tasa de regresión en tumores malignos de 1/60.000 a 100.000 pacientes. Materiales y Métodos: Femenino de 11 años con polidipsia, poliuria, pérdida de peso de 5 kg, ataxia, cefalea, pérdida de visión y diabetes insípida. TC con tumor dependiente de quiasma que ocupa la cisterna interpenduncular desplazando el hipotálamo ventralmente. Resultados: Se realizó biopsia excisional mediante abordaje pterional y resección microquirúrgica, durante el procedimiento transquirúrgico se encontró engrosamiento del quiasma y nervios ópticos. Se notificó astocitoma pilocítico de grado I de la OMS. En el seguimiento de dos años con resonancia magnética cerebral, observamos una regresión completa del tumor. Discusión: La citorreducción parcial del tumor, biopsia, radioterapia o quimioterapia juegan un papel en el inicio de la apoptosis del tumor. El trauma quirúrgico altera favorablemente la actividad biológica del tumor y el estado inmunológico del huésped. Conclusiones: Los mecanismos de regresión espontánea e involución espontánea del tumor residual después de la cirugía no se conocen. La apoptosis puede ser el denominador común, los posibles mecanismos incluyen factores inmunológicos, genéticos y biológicos.

Palabras clave: Regresión espontánea, astrocitoma pilocítico, tumores cerebrales, apoptosis.

Abstract

Introduction: They are defined as space-occupying lesions that present radiological characteristics of tumors and that resolve spontaneously during radiological follow-up. Spontaneous regression of tumors is a rare phenomenon, with a regression rate in malignant tumors of 1/60,000 to 100,000 patients. **Materials and Methods:** An 11-year-old female with polydipsia, polyuria, 5 kg weight loss, ataxia, headache, vision loss, and diabetes insipidus. CT with chiasm-dependent tumor occupying the interpenduncular cistern, displacing the hypothalamus ventrally. **Results:** An excisional biopsy was performed using a pterional approach, microsurgical resection + ultrasonic aspiration, during the trans-surgical procedure thickening of the chiasm and optic nerves was found. WHO Grade I Pilocytic Astocytoma was reported. In the two-year follow-up with magnetic resonance imaging of the brain, we observed complete tumor regression. **Discussion:** Partial cytoreduction of the tumor, biopsy, radiotherapy or chemotherapy play a role in the initiation of tumor apoptosis. Surgical trauma favorably

Correspondencia a: Abrahan Alfonso Tafur Grandett atafur.grandett@hotmail.com alters the biological activity of the tumor and the immunological status of the host. **Conclusions:** The mechanisms of spontaneous regression and spontaneous involution of residual tumor after surgery are not known. Apoptosis may be the common denominator, possible mechanisms include immunological, genetic and biological factors.

Key words: Spontaneous regression, pilocytic astrocytoma, brain tumors.

Introduction

They are defined as space-occupying lesions that present radiological characteristics of tumors and that resolve spontaneously during radiological follow-up7-16. Spontaneous regression of tumors is a rare phenomenon, with a regression rate in malignant tumors of 1/60,000 to 100,000 patients^{31, 32}. There have been sporadic reports of spontaneous regression of intracranial lesions including intracranial metastases from renal cell carcinoma, malignant lymphoma, and glioma associated with neurofibromatosis, pineal germinoma, optic pathway and hypothalamic gliomas associated with neurofibromatosis type 1 (NF1)^{22, 38}. Until now, the exact triggers that lead to spontaneous tumor regression are unknown³¹, however several hypotheses have been proposed regarding the mechanism of spontaneous regression, such as immunological responses, spontaneous apoptosis, hydration effects of drainage of the cerebrospinal fluid and radiation effects using diagnostic X-rays, but these proposed mechanisms remain controversial7,22,25. Parsa et al., suggested that partial debulking of the tumor, biopsy, radiotherapy, or chemotherapy may play a role in initiating tumor apoptosis²⁸. Others have further described needle biopsy or minor debulking as instigators of regression, citing growth factors and other endogenous reactions as the mechanism^{4,17,29,33}. Corticosteroid treatment can change the patient's total immune defense mechanism, which is then sufficient to eradicate the intracranial tumor^{22, 24}. It has also been observed that surgical trauma can favorably alter the biological activity of the tumor or the immunological status of the host^{1,27}. Cases of tectal tumor involution after endoscopic third ventriculostomy have been reported; tumor regression has also been experienced after placement of a ventriculoperitoneal shunt (PVS). Because many cases of malignant tumor regression occur after surgery, it is thought that immune function, which is temporarily reduced by surgical invasion and then exacerbated during the recovery period, may be involved in tumor regression²².

Material and Methods

An 11-year-old female, with a history of Chickenpox at 7 years of age, without complications. History of hospitalization due to a clinical picture compatible with hypopituitarism, for which they were referred to third level care. His condition began with polydipsia, polyuria (10 micturitions per day), weight loss (5 kg), asthenia, adynamia, occasionally ataxic gait (once a month), without triggers or mitigating factors. Subsequently, it presented with throbbing headache predominantly at night in the left parietal region, with frontal irradiation associated with occasional vomiting. Progressive loss of vision predominantly in the right eye. Simple skull CT, where a lesion occupying intracranial space is observed, integrating a diagnosis of probable pituitary adenoma + Diabetes Insipidus, A hormonal profile was performed with the following results: ACTH 22.90, Cortisol 1.92, IDF-1 29.0, total T3 157, total T4 7.18, TSH 2.7, Free T4 0.74, AFP 5.07, β Gonadotropin 1.20. The protocol was completed with CT and she was assessed by Pediatric Neurosurgery, where a chiasm-dependent tumor was reported occupying the entire interpenduncular cistern, displacing the hypothalamus ventrally (Figure 1). Probable Craniopharyngioma/Panhypopituitarism vs probable Pituitary Adenoma is suspected. Evaluation by Ophthalmology, Endocrinology and Oncology is requested. Steroid is started due to tumor ede-

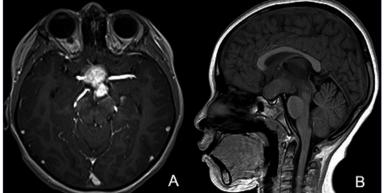

Figure 1. Initial study. A. Contrasted MRI in axial slice where a hyperintense image is observed in the sellar region which enhances the 30.6 x 24.9 mm contrast medium; B. T1-weighted MRI in sagittal slice where an isointense image is observed that displaces the hypothalamus ventrally and occupies the entire interpenduncular cistern.

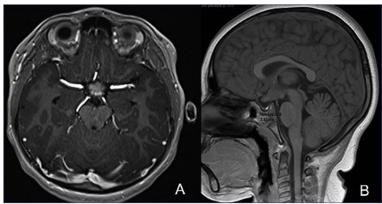

Figure 2. A. Contrast MRI in axial section, where a hyperintense image is observed in the sellar region with measurements of $13.4 \times 14.5 \text{ mm}$ with notable reduction in dimensions compared to the initial study; B. T1-weighted magnetic resonance in sagittal section, where an isointense image is observed in the sellar region, which does not generate displacement of the hypothalamus.

ma. Endocrinology indicated prior to the surgical procedure Levotrioxine 37.5 mcg (0.98 mcg/day) and Hydrocortisone 62.5 mg.

Results

An excisional biopsy was performed using a classic Pterional approach by microsurgical resection + ultrasonic aspiration, during the trans-surgery, significant thickening of the optic chiasm and optic nerves was found. A 0.7x 0.4x0.2 cm sample was sent reporting a WHO Grade I Pilocytic Astocytoma. He received 18 weeks of chemotherapy with Carboplatin (CBP), presenting visual impairment during the start of the induction scheme with Vincristine 1.5mg/m2 weekly for 4 weeks and CBP 175 mg/m² weekly for 4 weeks. Subsequently, he presented a good response to chemotherapy with visual recovery and a decrease in tumor volume. During a two-year follow-up with magnetic resonance imaging of the brain, we observed complete tumor regression (Figure 2). **Discussion**

Pediatric low-grade gliomas comprise a wide range of central nervous system tumors. These include diffuse astrocytomas, pilocytic astrocytomas, oligodendrogliomas, and others¹⁴. These tumors share the usual course of slow growth progression; however, progression to high-grade astrocytomas is possible for low-grade astrocytomas, and regression has rarely been reported¹². Spontaneous regression has not been widely reported in the literature. Several case reports demonstrate that this is a potential course for low-grade gliomas. Of the factors that have been suggested as positive associations for tumor regression, the association with neurofibromatosis has been the most widely reported⁽²⁹⁾. Pilocytic astrocytoma (PA) is the most common pediatric brain tumor and the second most common tumor in childhood⁽¹⁰⁾. PA is usually benign, often follows an indolent course, and is mostly slow-growing. In children, it most often occurs in the cerebellum but can develop throughout the neuraxis. Surgery is the treatment of choice^(6, 19). If total resection is achieved, the prognosis is favorable with a greater than 90% cure rate. However, in many cases tumor location in critical or deep areas (such as the brainstem, optic pathway, or hypothalamus) restricts resection options and alternative management options are required¹⁸. Patients with only partial resection have a worse prognosis and very unpredictable. Tumors may regrow or even progress to a more aggressive tumor, but spontaneous tumor regression has also been observed in cases of PsA^{11, 23, 36, 37}. It is estimated that 14% of all residual cerebellar astrocytomas may regress spontaneously. Due to the possibility of regression and the indolent nature of PA, some authors propose a "wait and see" strategy to avoid potential risks induced by additional therapies. Other authors favor aggressive surgical resection in combination with additional treatment strategies such as radiation and chemotherapy to control tumor growth^{2,26,35}. No statistically significant independent variables (symptoms, age, sex, histological grade or Ki-67 fraction) were found as predictors of spontaneous regression. Spontaneous involution of other types of low-grade astrocytoma is well recognized in children with NF1, both for optic pathway gliomas and at other intracerebral sites. There are individual case reports of regression of low-grade astrocytoma in children and young adults without NF1^{11,40}. The mechanisms of spontaneous tumor regression and spontaneous involution of residual tumor after surgery are not known. Although programmed cell death or apoptosis may be the common denominator, possible mechanisms include immunological, genetic, and biological factors. Terminal differentiation, in association with inflammation or apoptosis, whereby terminally differentiated cells are no longer capable of cell division and are therefore fatal, is another potential mechanism for spontaneous regression. Immunological mechanisms, including cell-mediated and humoral responses to tumor-associated antigens, can trigger apoptosis, resulting in spontaneous regression¹¹. Treatment options range from monitoring, conservative management to biopsy, partial debulking, radical surgical excision, chemotherapy, and radiotherapy. Surgical resection, rather than biopsy, is often recommended for rapid symptom control. Radiation therapy and chemotherapy are often avoided for higher grade tumors or as an adjunct to surgery. A recent review of adjuvant therapy for astrocytomas showed that combination chemotherapy, regardless of regimen, has disappointing results^{3,9,29}. The most commonly used regimen of carboplatin and vincristine achieves 5% complete responses and 28% complete responses. partial answers. Chemotherapy is often reserved for children who have failed treatment with surgery and radiation therapy, or who are too young to be treated

	Table 1. Cases of tumor regression from 1982 to 2020									
	Author	Sex/ age	Pathology diagnosis	Presentation	Treatment	Steo- roid use	Time to regres- sion	Tracing	Regres- sion amount	Regression hypothesis
1	Lam, et al. 1982 ⁷	M/50 Y	Hepatocarci- noma	Cirrhosis	Antibiotic the- rapy for SBP	No	6 Mo	4 Y	Total	HAV infection, immune res- ponse
2	Venes, et al. 1984 ³³	F/18 Y	Pilocytic As- trocytoma	NF1	Biopsy	Yes	18 Mo	26 Mo	Total	Immune res- ponse, NF1
3	Holmes, et al. 198635	M/32 Y	Testicular Se- minoma	Scrotal Growth And Pain	Orchiectomy/ CDDP	No	1 Y	N/R	Total	Surgical trauma
4	Sugita, et al. 1988 ¹⁴	F/ 63 Y	N o n – Hodgkin's Lymphoma	Headache, B Symptoms	Tumor resec- tion	Yes	8 Mo	1 Y	Total	Immune res- ponse, NF1
5	Leisti, et al. 1996 ¹⁸	M/ 8 Y	Pilocytic As- trocytoma	NF1	Biopsy	Yes	12 Y	18 Y	Total	Immune res- ponse, NF1
6	Fujima- ki, et al. 1999 ¹	M/ 39 Y	Germinoma	Headache, sei- zures, parinaud syndrome	Tumor resec- tion	Yes	8 D	2 Y	Total	Surgical trau- ma, immune response
7	Murai, et al. 2000 ¹³	M/ 17 Y	Pineal Gland/ Germinoma	Decreased vi- sual acuity, hy- drocephaly	VPS	No	1 Y	N/R	Partial	Surgical trau- ma, VPS
8	Di Chiri- co, et al. 200136	F/ 16 Y	N/D	Headache	ETV	No	6 Mo	3 Y	Partial	Surgical trau- ma, VPS
9	Masou- di, et al. 2007 ³⁷	M/17 Y	Germinoma	Headache, redu- ced visual acuity	ETV	Yes	5 D	17 Mo	Partial	Steroid treatment
10		F/6 Y					1 Y			
11		M/2 Y					2 Y			
12		F/4 Y					1 Y			
13		F/6 Mo					2 Y			
14	R o z e n , W.M et al. 200819	F/3 Y	Pilocytic as- trocytoma	NF1	N/R	N/R	6 Y	N/R	N/R	NF1
15		M/3 Y					4 Y			
16		F/4 Y					1 Y			
17		M/13 Y					1 Y			
18		M/2 Y					8 Y			
19	Si, et al. 2010 ³⁸	M/18 Y	Germinoma	Amnesia, blurred vision	None	No	12 D	N/R	Total	Radiotherapy
20	Sakai, et al. 2011 ³⁹	M/20 Y	Pilocytic As- trocytoma	Seizures	VPS, ETV, biopsy	No	N/R	4 Y	Partial	No relationship found
21	Galloway, et.al 2016²	F/73 Y	Who grade I meningioma	Headache, cog- nitive impairment	ETV, biopsy	Yes	7 D	3 Y	Partial	Tumor stroke
22	Matton- go et al. 2016 ⁴⁰	M/3 Mo	Low-Grade Glioma	Macrocranium	ETV, biopsy	No	3 Mo	10 Y	Total	Tumor stroke, VPS
23	Franco, et al. 2020	F/9 Y	Pilocytic as- trocytoma	Diabetes insipi- dus	Biopsy	Yes	9 Y	2 Y	Total	Surgical trauma
CDDP: Cisplatin; D: Days; ETV: Endoscopic third ventriculostomy; F: Female; HAV: Hepatitis A virus; M: Male; Mo: Months; N/D: No diagno- sis; NF1:Neurofibromatosis Type 1; N/R: No report; SBP: Spontaneus bacterial peritonitis; VPS: Ventricle peritoneal shunt; Y: Years.										

with radiation. Radiotherapy has had similarly disappointing results, with recent findings suggesting that both lower dose (45 Gy) and higher dose (60 Gy) regimens show no difference in outcomes^(13, 29). We conducted a review of the international literature where we found 23 cases of tumor regression due to different hypotheses and types of tumors, from 1982 to 2020 when we reported our case, which is detailed in Table 1^{5,7,8,16}

Conclusion

The mechanisms of spontaneous regression and spontaneous involution of residual tumor after surgery are not known. Apoptosis may be the common denominator, possible mechanisms include immunological, genetic and biological factors. Spontaneous regression has been observed in the literature at a minimum of 7 months and a maximum of 4 years 2 months. In addition to early postoperative examination performed 24-48 hours after surgery, surveillance imaging at 6-month intervals for the first year is recommended. Sixmonth intervals for the following 2 years would detect those with late tumor progression and annually for a further 2 years would reliably detect those children in whom late spontaneous regression would occur. In conclusion, residual tumor after initial surgical resection following a "watch and wait" policy (surveillance imaging) may regress or progress. Surveillance imaging at 6-month intervals for the first 2 years is recommended for all children with known residual disease. Scanning should be continued at 3, 4, and 5 years after the initial surgery, and then every two years if residual tumor is still present at 5 years after surgery. This regimen would detect not only children with progressive or recurrent disease, but also those with spontaneous regression, a phenomenon that may occur later than disease progression.

References

- Alkhani A, Boop F. Involution of enhancing intrinsic tectal tumors after endoscopic third ventriculostomy. Report of two cases. J Neurosurg.1999;91(5):863-6.
- Buder T, Deutsch A, Klink B. Model-based evaluation of spontaneous tumor regression in pilocytic astrocytoma. PLoS Comput Biol. 2015;11(12):e1004662.
- Burzynski SR. Treatments for astrocytic tumors in children: Current and emerging strategies. Paediatr Drugs. 2006;8(3):167-78.
- Colosimo C, Cerase A, Maira G. Regression after biopsy of a pilocytic opticochiasmatic astrocytoma in a young adult without neurofibromatosis. Neuroradiology. 2000;42(5):352-6. DOI:10.1007/s002340050897.
- Di Chirico A, Di Rocco F, Velardi F. Spontaneous regression of a symptomatic pineal cyst after endoscopic third-ventriculostomy. Childs Nerv Syst. 2001;17(1-2):42-6.
- Dirven CM, Mooij JJ. Cerebellar pilocytic astrocytoma: a treatment protocol based upon analysis of 73 cases and a review of the literature. Childs Nerv Syst. 1997;13(1):17-23. DOI:10.1007/s003810050033.
- Fujimaki T, Mishima K, Asai A, Suzuki I, Kirino T. J Neurooncol. 1999;41(1):65-70.

- Galloway L, Hayhurst C. Rapid regression of a symptomatic pineal region meningioma after presumed spontaneous central infarction. Acta Neurochir. 2016;158(8):1601-2.
- González J, Gilbert MR. Treatment of astrocytomas. Curr Opin Neurol. 2005;18(6):632-8.
- Gronych, J., Korshunov, A., Bageritz, J., Milde, T., Jugold, M., Hambardzumyan, D., Remke, M., Hartmann, C., Witt, H., Jones, D. R., Witt, O., Heiland, S., Bendszus, M., Holland, E. C., Pfister, S. M., & Lichter, P. An activated mutant BRAF kinase domain is sufficient to induce pilocytic astrocytoma in mice. J Clin Invest. 2011;121(4):1344-8.
- Gunny RS, Hayward RD. Spontaneous regression of residual low-grade cerebellar pilocytic astrocytomas in children. Pediatr Radiol. 2005;35(11):1086-91.
- Hoffman, H. J., Soloniuk, D. S., Humphreys, R. P., Drake, J. M., Becker, L. E., De Lima, B. O., & Piatt, J. H. Management and outcome of low-grade astrocytomas of the Midline in children. Neurosurgery. 1993;33(6):964.
- Karim, A. B. M. F., Maat, B., Hatlevoll, R., Menten, J., Rutten, E. H. J. M., Thomas, D., Mascarenhas, F., Horiot, J., Parvinen, L., Van Reijn, M., Jager, J. J., Fabrini, M. G., Van Alphen, A. M., Hamers, H., Gaspar, L. E., Noordman, E., Pierart, M., & Van Glabbeke, M. A randomized trial on dose-response in radiation therapy of low-grade cerebral glioma: EORTC Study 22844. Int J Radiat Oncol Biol Phys. 1996;36(3):549-56. DOI:10.1016/s0360-3016(96)00352-5.
- Kaye AH, Walker DG. Low grade astrocytomas: controversies in management. J Clin Neurosci. 2000;7(6):475-83. DOI:10.1054/ jocn.2000.0774.
- Kheiri G, Habibi Z, Nejat F. Spontaneous regression of congenital brain tumors: a report of two cases. Childs Nerv Syst. 2021;37(12):3901-5.
- Lam KC, Ho JC, Yeung RT. Spontaneous regression of hepatocellular carcinoma: a case study. Cancer. 1982;50(2):332-6.
- Leisti EL, Pyhtinen J, Poyhonen M. Spontaneous decrease of a pilocytic astrocytoma in neurofibromatosis type 1. AJNR Am J Neuroradiol. 1996;17(9):1691-4.
- Loh, J., Lieu, A., Chai, C., Hwang, S., Kwan, A., Wang, C., & Howng, S. Arrested growth and spontaneous tumor regression of partially resected low-grade cerebellar astrocytomas in children. Childs Nerv Syst. 2013;29(11):2051-5. DOI:10.1007/s00381-013-2113-9.
- Louis, D. N., Perry, A., Wesseling, P., Brat, D. J., Cree, I. A., Figarella-Branger, D., Hawkins, C., Ng, H. K., Pfister, S. M., Reifenberger, G., Soffietti, R., Von Deimling, A., & Ellison, D. W. The 2021 WHO classification of tumors of the Central Nervous System: A summary. Neuro Oncol. 2021;23(8):1231-51.
- Masoudi, A., Amini, E., Wolff, J. E. A., Fuller, G. N., Ketonen, L., & Mahajan, A. Shrinkage of germinoma by dexamethasone only. Pediatr Blood Cancer. 2008;50(5):1079. DOI:10.1002/ pbc.21421.
- Mattogno, P. P., Frassanito, P., Massimi, L., Tamburrini, G., Novello, M., Lauriola, L., & Caldarelli, M. Spontaneous regression of pineal lesions: Ghost tumor or pineal apoplexy? World Neurosurg. 2016;88:64-9. DOI:10.1016/j.wneu.2015.12.080.
- Murai Y, Kobayashi S, Mizunari T, Ohaki Y. Spontaneous regression of a germinoma in the pineal body after placement of a ventriculoperitoneal shunt: Case report. J Neurosurg. 2000;93(5):884-6. DOI:10.3171/jns.2000.93.5.0884.
- 23. Ogiwara H, Bowman RM, Tomita T. Long-term follow-up

of pediatric benign cerebellar astrocytomas. Neurosurgery. 2012;70(1):40-7;.

- Omland H, Fosså SD. Spontaneous regression of cerebral and pulmonary metastases in renal cell carcinoma. Scand J Urol Nephrol. 1989;23(2):159-60.
- Ono H, Shin M, Takai K, Oya S, Mukasa A, Saito N. Spontaneous regression of germinoma in the pineal region before endoscopic surgery: a pitfall of modern strategy for pineal germ cell tumors. J Neurooncol. 2011;103(3):755-8.
- Palma L, Celli P, Mariottini A. Long-term follow-up of childhood cerebellar astrocytomas after incomplete resection with particular reference to arrested growth or spontaneous tumour regression. Acta Neurochir. 2004;146(6):581-588.
- Park SK, Wallace H, Brody J, Blakemore W. Immunosuppressive effect of surgery. Lancet. 1971;297(7689):53-5. DOI:10.1016/ s0140-6736(71)90777-x.
- Parsa, C. F., Hoyt, C. S., Lesser, R. L., Weinstein, J. M., Strother, C. M., Muci-Mendoza, R., Ramella, M., Manor, R. S., Fletcher, W. J., Repka, M. X., Garrity, J. A., Ebner, R. N., Monteiro, M. L. R., McFadzean, R. M., Rubtsova, I. V., & Hoyt, W. F. Spontaneous regression of optic gliomas: thirteen cases documented by serial neuroimaging. Arch Ophthalmol. 2001;119(4):516-29.
- Rozen WM, Joseph S, Lo PA. Spontaneous regression of lowgrade gliomas in pediatric patients without neurofibromatosis. Pediatr Neurosurg. 2008;44(4):324-8.
- Sakai, K., Miyahara, T., Tsutsumi, K., Kaneko, T., Fukushima, M., Tanaka, Y., & Hongo, K. Spontaneous regression of multicentric pilocytic astrocytoma with CSF dissemination in an adult. Brain Tumor Pathol. 2011;28(2):151-6. DOI:10.1007/s10014-010-0015-z.
- Schipmann, S., Keurhorst, D., Köchling, M., Schwake, M., Heß, K., Sundermann, B., Stummer, W., & Brentrup, A. Regression of pineal lesions: Spontaneous or iatrogenic? A case report and

systematic literature review. World Neurosurg. 2017;108:939-947.e1. DOI:10.1016/j.wneu.2017.08.106.

- Schipmann S, Schwake M. Quality indicators in cranial neurosurgery: Which are presently substantiated? A systematic review. World Neurosurg. 2017;104:104-12.
- Schmandt SM, Packer RJ, Vezina LG, Jane J. Spontaneous regression of low-grade astrocytomas in childhood. Pediatr Neurosurg. 2000;32(3):132-6.
- Si, S. J., Khatua, S., Dhall, G., Nelson, M. D., Gonzalez-Gomez, I., & Finlay, J. L. Regression of primary CNS germinoma after dexamethasone administration: a case report. Pediatr Hematol Oncol. 2010;27(3):237-43.
- Smith, J. S., Chang, E. Y., Lamborn, K. R., Chang, S. M., Prados, M. D., Cha, S. I., Tihan, T., VandenBerg, S. R., McDermott, M. W., & Berger, M. S. Role of extent of resection in the longterm outcome of low-grade hemispheric gliomas. J Clin Oncol. 2008;26(8):1338-45.
- Smoots DW, Geyer JR, Berger MS. Predicting disease progression in childhood cerebellar astrocytoma. Childs Nerv Syst. 1998;14(11):636-48.
- Steinbok P, Poskitt K, Hendson G. Spontaneous regression of cerebellar astrocytoma after subtotal resection. Childs Nerv Syst. 2006;22(6):572-6.
- Sugita, Y., Shigemori, M., Yuge, T., Iryo, O., Kuramoto, S., Nakamura, Y., & Morimatsu, M. Spontaneous regression of primary malignant intracranial lymphoma. Surg Neurol. 1988;30(2):148-52.
- Tamiaki, H., Klimberg, I. W., Stonesifer, K. J., Kramer, B. S., & Wajsman, Z. Spontaneous regression of testicular seminoma: case report. J Urol. 1986;135(4):795-6.
- Venes JL, Latack J, Kandt RS. Postoperative regression of opticochiasmatic astrocytoma: a case for expectant therapy. Neurosurgery. 1984;15(3):421-3.